# Rising Concern: Second Case of Mpox Confirmed in Kerala, India

Category: Health

written by News Mall | September 27, 2024



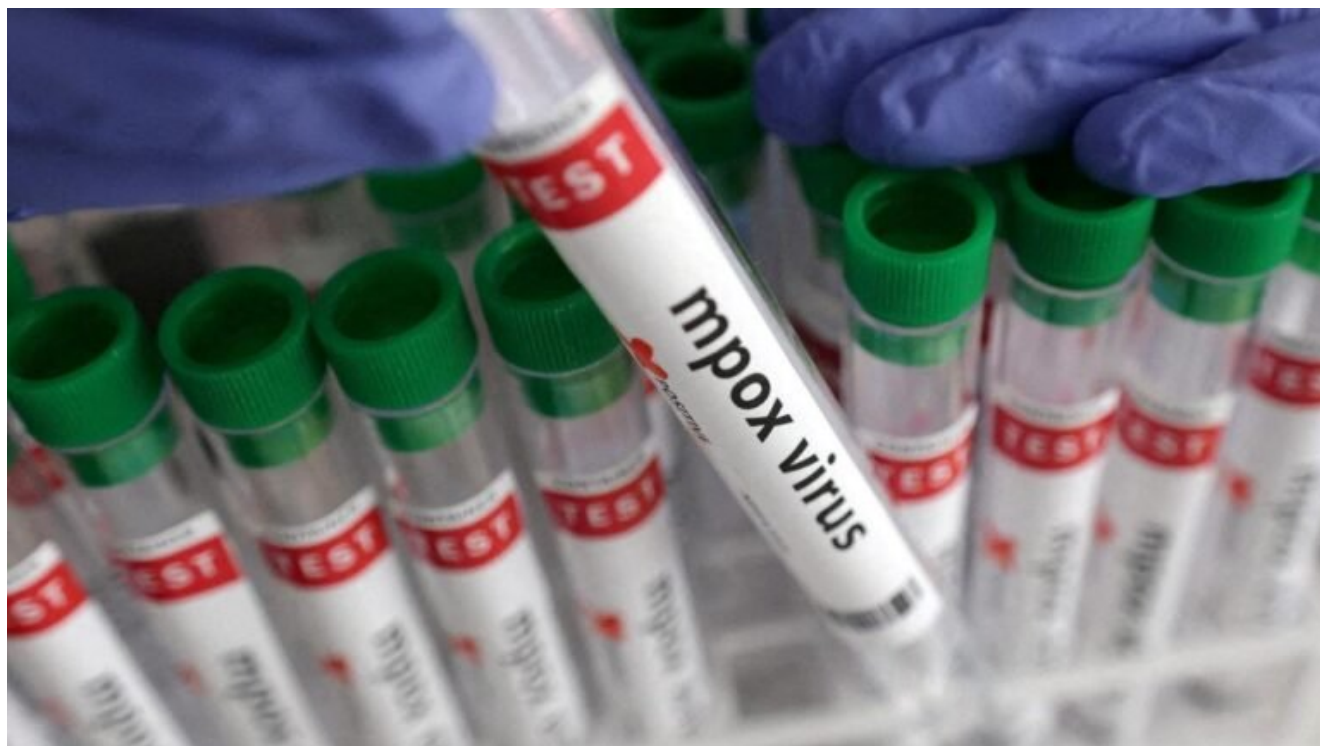

## Overview of Mpox and Its Symptoms

Mpox, formerly known as Monkeypox, is a viral zoonotic disease caused by the Mpox virus, which is part of the Orthopoxvirus genus, similar to the variola virus that causes smallpox. Originally identified in laboratory monkeys in 1958, Mpox primarily circulates among certain animal populations in Africa, including rodents and primates. However, the disease can be transmitted to humans, resulting in outbreaks that have raised public health concerns globally.

The virus primarily spreads through direct contact with the lesions, bodily fluids, or respiratory secretions of infected individuals or animals. Transmission can also occur through

contaminated materials, such as bedding or clothing, that come into contact with infected individuals. Human-to-human transmission is less common but can happen through close physical interaction, making understanding the transmission dynamics critical for containment efforts.

Symptoms of Mpox typically manifest one to two weeks following exposure and can be similar to those seen with smallpox, though generally less severe. Initial signs of infection often include fever, headache, muscle aches, and fatigue, which can be accompanied by lymphadenopathy, distinguishing it from smallpox. Following these early symptoms, a characteristic rash develops, beginning as flat lesions that progress to raised bumps and eventually pustules, often evident on the face and extremities.

As of the recent developments in Kerala, India, health authorities have emphasized the importance of timely detection and response to Mpox cases, given their potential to escalate into larger outbreaks. With reported data indicating that the majority of infections are seen in individuals aged 18 to 44 years, public awareness and education about Mpox symptoms and transmission are essential to mitigate risks associated with this infectious disease.

## **The Recent Cases in Kerala: Details and Response**

The emergence of mpox in Kerala, India, has raised significant public health concerns, particularly with the confirmation of a second case. The first case involved a 30-year-old male who had recently traveled to a foreign country where mpox was reported. After returning to Kerala, he exhibited symptoms including fever and rash, leading to his immediate hospitalization. Subsequent testing confirmed a positive diagnosis for mpox, prompting health authorities to initiate contact tracing procedures to identify potential exposure.

The second case, reported shortly afterward, involves a 22-year-old male who is connected to a known cluster linked to the first patient. This individual began experiencing similar symptoms, such as lesions and systemic symptoms, thereby raising alarms within the local health community. Following the second diagnosis, the Health Department intensified its efforts in monitoring and managing the situation, ensuring that both patients received proper medical care. Their conditions are presently stabilized, with ongoing treatment provided in a designated healthcare facility.

In response to the rising concerns, local health authorities have implemented a series of measures focused on enhancing the surveillance and testing capacities within the state. Medical teams have been deployed to conduct extensive contact tracing among individuals who may have interacted with the confirmed patients. Public health announcements have been issued to educate the community about the symptoms of mpox, transmission methods, and the importance of seeking immediate medical attention when experiencing any related signs. The cooperation between government health services and the public is deemed critical in controlling the potential spread of mpox, ensuring that timely information is disseminated and precautions are taken by all residents in the vicinity.



Mpox Virus

## Preventive Measures and Public Health Recommendations

The recent confirmation of a second case of Mpox in Kerala, India, underscores the urgency of implementing effective preventive measures. Communities and individuals must be proactive to mitigate the spread of this infection. Fundamental to this effort is the promotion of good hygiene practices. Frequent handwashing with soap and water or the use of alcohol-based hand sanitizers can significantly reduce the risk of transmission. Individuals are encouraged to avoid close physical contact with those exhibiting symptoms associated with Mpox, such as rashes or flu-like symptoms.

Vaccination plays a critical role in the containment of Mpox. It is essential that individuals remain informed about the availability of vaccines and the recommendations set forth by local health authorities. Those who are at higher risk, such as healthcare workers and individuals in close contact with infected persons, should consider vaccination as a preventive

strategy. Public health departments often provide information regarding vaccine eligibility, administration sites, and the importance of timely vaccination.

Raising awareness within communities is imperative for the effective management of Mpox. Health organizations must focus on disseminating information through educational campaigns to inform individuals about the signs and symptoms of the virus, thus enabling prompt recognition and response. Community gatherings and seminars can serve as platforms for sharing essential details, discussing preventive strategies, and addressing any misconceptions surrounding Mpox.

Furthermore, adherence to public health guidelines cannot be overstated. Citizens are advised to stay updated with the latest public health notices and recommendations from health departments. Reporting suspected cases to health officials promptly can contribute to containment efforts. Ultimately, the collective action of individuals and communities, guided by informed public health measures, is key in reducing the risk of Mpox infection and protecting public health.

## **Looking Ahead: Implications of the Mpox Outbreak**

The confirmation of a second case of Mpox in Kerala highlights significant concerns for public health and socio-economic structures in the region and beyond. As the outbreak unfolds, it is essential to evaluate its implications on healthcare systems, societal dynamics, and future health policies. The resurgence of Mpox, a viral disease previously rare in India, raises questions about the preparedness of healthcare infrastructure to manage such emergent threats.

From a socio-economic perspective, Mpox can have far-reaching effects. If not contained effectively, outbreaks can hinder local economies due to increased healthcare costs, reduced

productivity from sick individuals, and potential restrictions on movement. Communities may experience heightened anxiety and uncertainty, impacting mental health and social cohesion. Additionally, vulnerable populations, including low-income groups, could be disproportionately affected, revealing inequalities that require urgent attention.

Healthcare systems must act swiftly to address these challenges. This includes enhancing surveillance methods to monitor Mpox cases accurately, ensuring prompt responses to outbreaks, and offering medical care to affected individuals. There is a critical need for collaboration among public health authorities, international organizations, and local governments to devise robust strategies for managing such infectious diseases. Furthermore, the role of global health partnerships becomes paramount in sharing information, resources, and best practices to combat the spread of Mpox.

Lastly, ongoing research into the Mpox virus and similar pathogens is essential to foster a proactive approach in the public health domain. Advancements in vaccine development, treatments, and understanding of disease transmission will be necessary to prepare effectively for future outbreaks. By prioritizing these avenues, India can enhance its resilience against not only Mpox but other infectious diseases that may pose risks in the years to come.